

Pelvic mass in a young woman with a background of ovarian dysgerminoma: differential diagnosis

Emídio Vale-Fernandes, Fedra Rodrigues, Carla Monteiro, Paula Serrano

Department of Obstetrics and Gynaecology, Hospital de Braga, Braga, Portugal

Correspondence to

Dr Emídio Vale-Fernandes, emidio.vale.fernandes@gmail.com

Accepted 31 October 2015

DESCRIPTION

A dysgerminoma is a very rare and malignant tumour originating from the ovarian primordial germ cells. Germ cell tumours account for 2.6% of all ovarian malignant tumours and about 70% of cases of ovarian cancer in the early decades of life, and are found very rarely thereafter.^{1 2}

The authors describe the case of a previous healthy 22-year-old woman, nulligravida, with a history of right ovarian dysgerminoma FIGO (International Federation of Gynaecology and Obstetrics) stage IC (conservative fertility surgery with full staging—right salpingo-oophorectomy,

conservation of the uterus and left adnexae with positive peritoneal lavage cytology for malignant cells, without residual neoplasia and no nodal metastases, and negative left ovary and peritoneal biopsies—and three cycles of adjuvant chemotherapy with the bleomycin/etoposide/cisplatin scheme, had been performed). Five months after surgical staging and chemotherapy treatment, the patient was admitted in the emergency ward, because of pain in the left iliac fossa, with a bulky pelvic mass

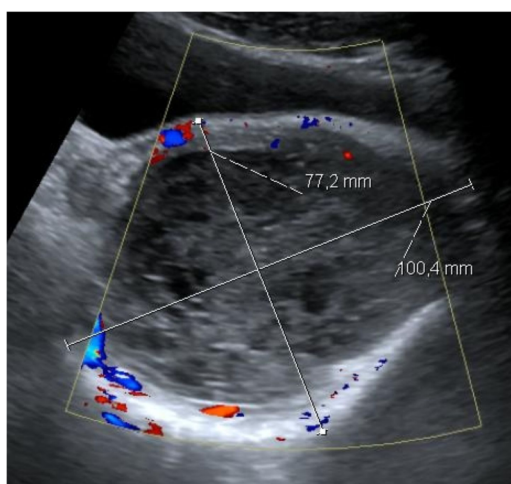

Figure 1 Ultrasound findings—complex cystic left adnexal mass with large transverse diameter of 77.2 mm causing mass effect on the bladder (represented on the left top of the image). There were no suspicious findings on Doppler.

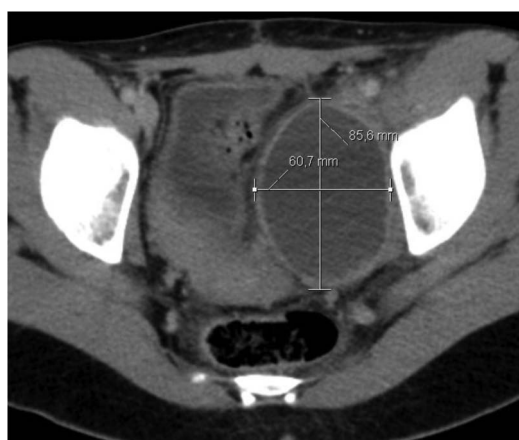

Figure 2 Pelvic CT findings—large cystic left adnexal mass (large anteroposterior diameter of 85.6 mm).

Learning points

- ▶ Ovarian germ cell tumours often present with pain and/or abdominal mass and are usually unilateral, except dysgerminomas, which in 15% of cases are bilateral. Seventy per cent of cases are diagnosed in FIGO (International Federation of Gynaecology and Obstetrics) stage I. Staging is surgical, according to the FIGO staging scheme, common to epithelial tumours. The pelvic recurrence in this type of tumour can occur in 20% of patients, usually in the first 24 months after therapy.^{1–3}
- ▶ Unilateral salpingo-oophorectomy is a surgical procedure with minimal tumour resection in this type of tumour and is indicated in young women, with the intention of preserving fertility if the uterus and contralateral ovary do not present with abnormalities.²
- ▶ The current standard treatment of ovarian cancer consists of primary debulking surgery followed by adjuvant chemotherapy. Pelvic and para-aortic lymphadenectomy forms an integral part of the stage surgery and may be associated with intraoperative and postoperative complications (one of the most common postoperative complication is the development of a lymphocoele). So a postoperative lymphocoele should always be included in the differential diagnostic approach to postsurgical pelvic masses appearing after staging ovarian cancer (vs pelvic tumour recurrence or, as in this specific case, co-existing primary bilateral dysgerminoma, with the need for intraoperative evaluation of the contralateral ovary preserved in the primary surgery being imperative).³ Treatment of asymptomatic lymphocoeles is conservative, with these ending up reabsorbed. In the case of bulky infected lymphocoeles, or those associated with pain and compression of adjacent organs, draining, if possible percutaneously, is recommended.



CrossMark

To cite: Vale-Fernandes E, Rodrigues F, Monteiro C, et al. *BMJ Case Rep* Published online: [please include Day Month Year] doi:10.1136/bcr-2015-212550

Figure 3 Pelvic MR findings confirming the results of the pelvic ultrasound and CT scan with the differential diagnosis of possible postoperative lymphocoele (A—para-sagittal T2-weighted image showing large cystic left adnexal lesion/lymphocoele containing debris (larger diameter of 98.1 mm); B—axial T1-weighted image showing large cystic thick-walled left adnexal tumour/lymphocoele causing a mass effect on the bladder (large anteroposterior diameter of 89.1 mm)).

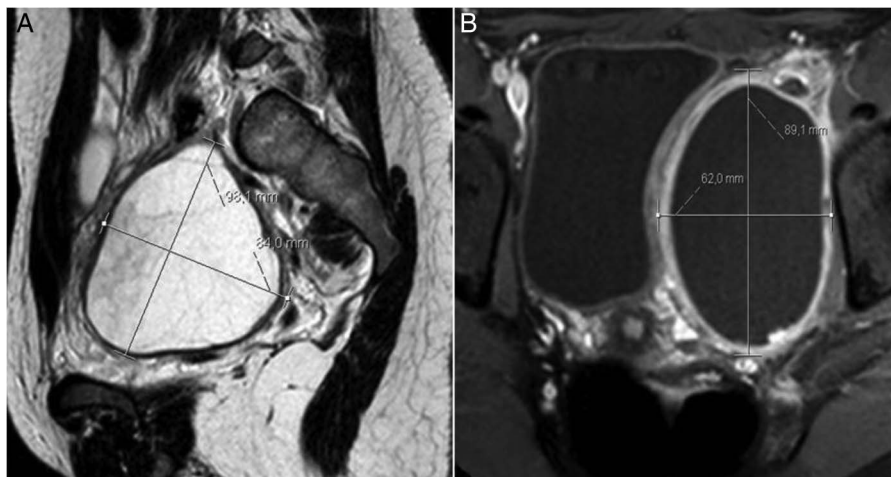

bulging on the left vaginal fornix in the gynaecological examination. Pelvic ultrasound showed a suspected 100.4×77.2 mm left cystic adnexal mass with multiple and small septa (figure 1), confirmed by pelvic CT (figure 2) and MRI (figure 3). With supposed pelvic recurrence, the patient underwent laparotomy and a large lymphocoele was found and drained. The left ovary had a normal macroscopic appearance.

The follow-up period for 5 years did not reveal any clinical, analytical (the tumour markers— β -human chorionic gonadotropin, α -fetoprotein, lactate dehydrogenase—were always negative since the initial diagnosis of dysgerminoma) or imaging abnormalities.

Acknowledgements The authors would like to thank the Departments of Obstetrics and Gynaecology, and Radiology (Hospital de Braga), for collaborating.

Contributors EV-F, FR, CM and PS evaluated the patient in inpatient clinic. PS followed the patient in outpatient clinic. PS, CM and EV-F performed the surgery. EV-F collected the data and wrote the manuscript. All the authors were involved in the conception of the work and revised it critically for important intellectual content. The authors approved the final version to be submitted/published.

Competing interests None declared.

Patient consent Obtained.

Provenance and peer review Not commissioned; externally peer reviewed.

REFERENCES

- 1 Tewari K, Cappuccini F, Disaia PJ, et al. Malignant germ cell tumors of the ovary. *Obstet Gynecol* 2000;95:128–33.
- 2 Zalel Y, Piura B, Elchalal U, et al. Diagnosis and management of malignant germ cell ovarian tumors in young females. *Int J Gynaecol Obstet* 1996;55:1–10.
- 3 Petru E, Tamussino K, Lahousen M, et al. Pelvic and paraaortic lymphocysts after radical surgery because of cervical and ovarian cancer. *Am J Obstet Gynecol* 1989;161:937–41.

Copyright 2015 BMJ Publishing Group. All rights reserved. For permission to reuse any of this content visit <http://group.bmj.com/group/rights-licensing/permissions>.
BMJ Case Report Fellows may re-use this article for personal use and teaching without any further permission.

Become a Fellow of BMJ Case Reports today and you can:

- ▶ Submit as many cases as you like
- ▶ Enjoy fast sympathetic peer review and rapid publication of accepted articles
- ▶ Access all the published articles
- ▶ Re-use any of the published material for personal use and teaching without further permission

For information on Institutional Fellowships contact consortiasales@bmjgroup.com

Visit casereports.bmj.com for more articles like this and to become a Fellow